

Otterbein University

Digital Commons @ Otterbein

Nursing Student Class Projects (Formerly MSN)

Student Research & Creative Work

Fall 2014

Hereditary Spherocytosis

Dolores Loeser

Otterbein University, dolores.loeser@otterbein.edu

Follow this and additional works at: https://digitalcommons.otterbein.edu/stu_msn



Part of the [Hemic and Lymphatic Diseases Commons](#), [Medical Pathology Commons](#), and the [Nursing Commons](#)

Recommended Citation

Loeser, Dolores, "Hereditary Spherocytosis" (2014). *Nursing Student Class Projects (Formerly MSN)*. 21. https://digitalcommons.otterbein.edu/stu_msn/21

This Project is brought to you for free and open access by the Student Research & Creative Work at Digital Commons @ Otterbein. It has been accepted for inclusion in Nursing Student Class Projects (Formerly MSN) by an authorized administrator of Digital Commons @ Otterbein. For more information, please contact digitalcommons07@otterbein.edu.

Hereditary Spherocytosis

Dolores P Loeser, RN

Department of Pediatric Surgery, Nationwide Children's Hospital.

Otterbein University
Westerville, Ohio

Columbus, Ohio

Definition

Hereditary Spherocytosis (HS) is a hemolytic anemia where red blood cell membranes are spherical unlike common red blood cells, which are flat and round. In individuals with HS the spleen does not recognize these amorphous cells and destroys—rather filters—they them, making the individual anemic (MedlinePlus, 2013).

HS is an autosomal dominant, or recessive autosomal inherited blood disease (Huq, Pietroni, Rahman & Alam, 2010)

HS happens in 1 in 2,000 of the Caucasian population in or from Northern Europe (MedlinePlus, 2013).

The proteins involved in HS are ankyrin-1, α -spectrin, β -spectrin, band 3, and protein 4.2. Hyperbilirubinemia is a common symptoms in neonates with HS. According to Christensen and Henry (2010) hyperbilirubinemia is sometimes miss as a diagnose for HS (Christensen & Henrym 2010).



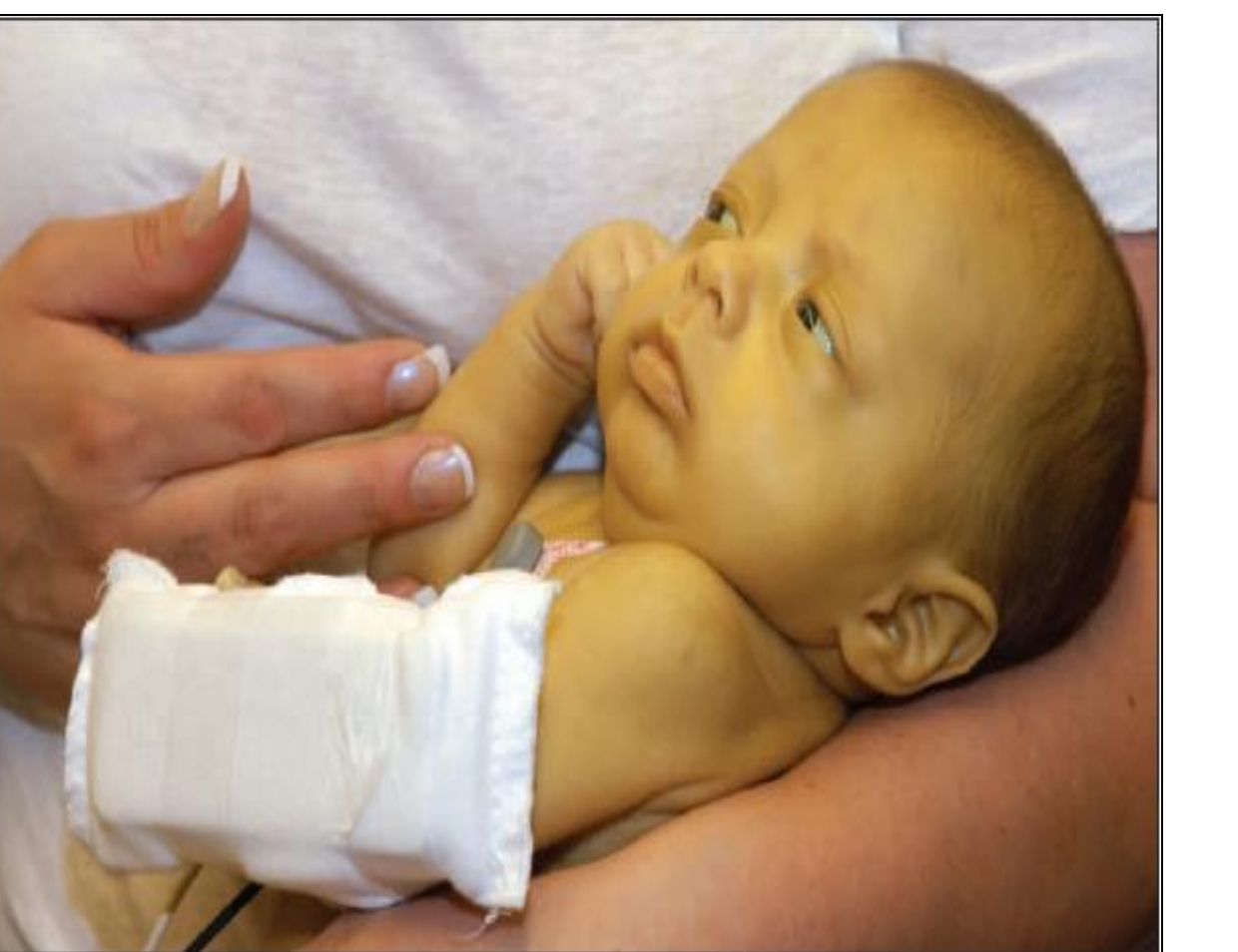

Jaundice



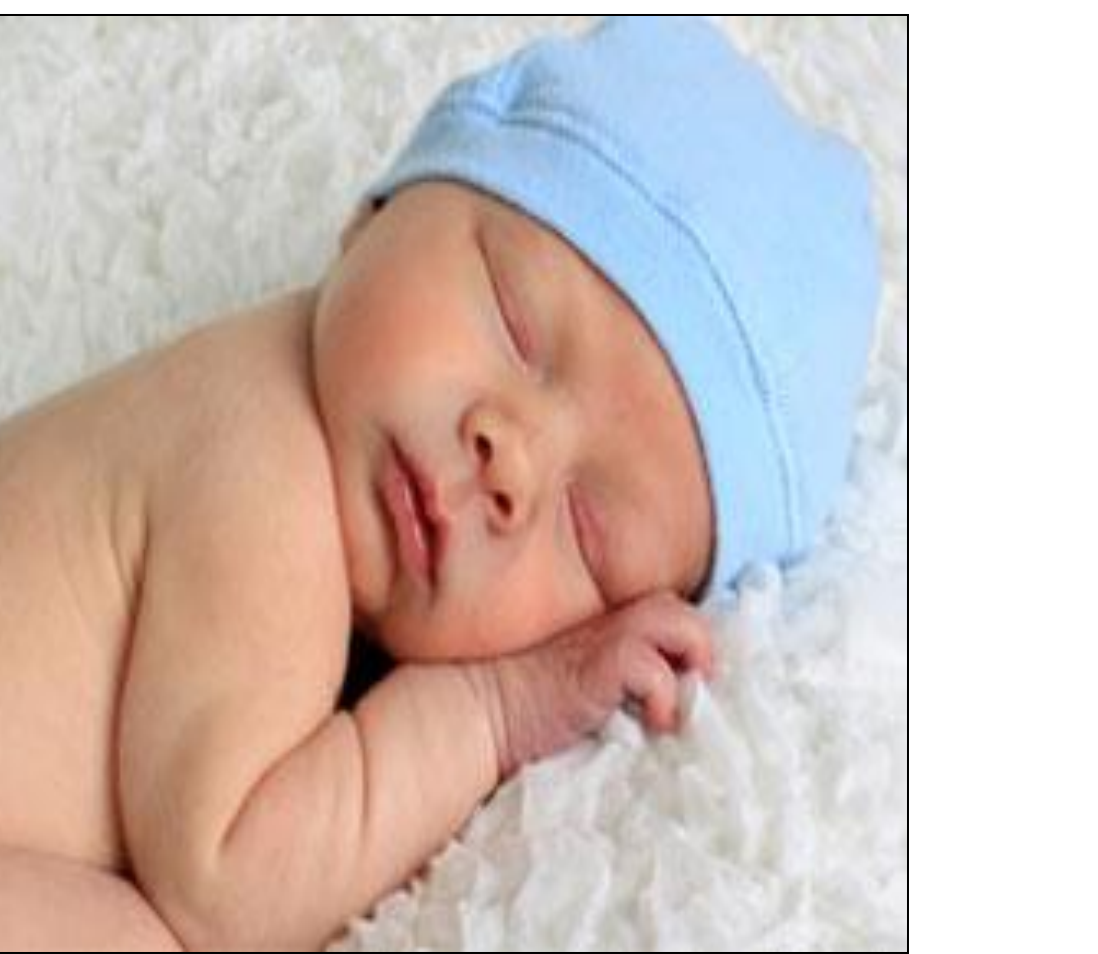

Normal

Symptoms

HS symptoms:

- Anemia and increased bilirubin in newborns
- In older children: varies from fatigue, palor of the skin, enlarged spleen or weakness
- In some cases: gallstones, (Huq, Pietroni, Rahman & Alam, 2010)
- Aplastic crisis due to Pavovirus B19 infection (Bharne, Gowler, Dias, 2012).

Diagnosis

- Peripheral blood smear
- Family history
- Osmotic fragility test
- Acid glycerol lysis time test (AGLT)
- Cryochemolysis test
- Eosin-5'-maleimide (EMA)-binding test.(King & Zanella, 2013).



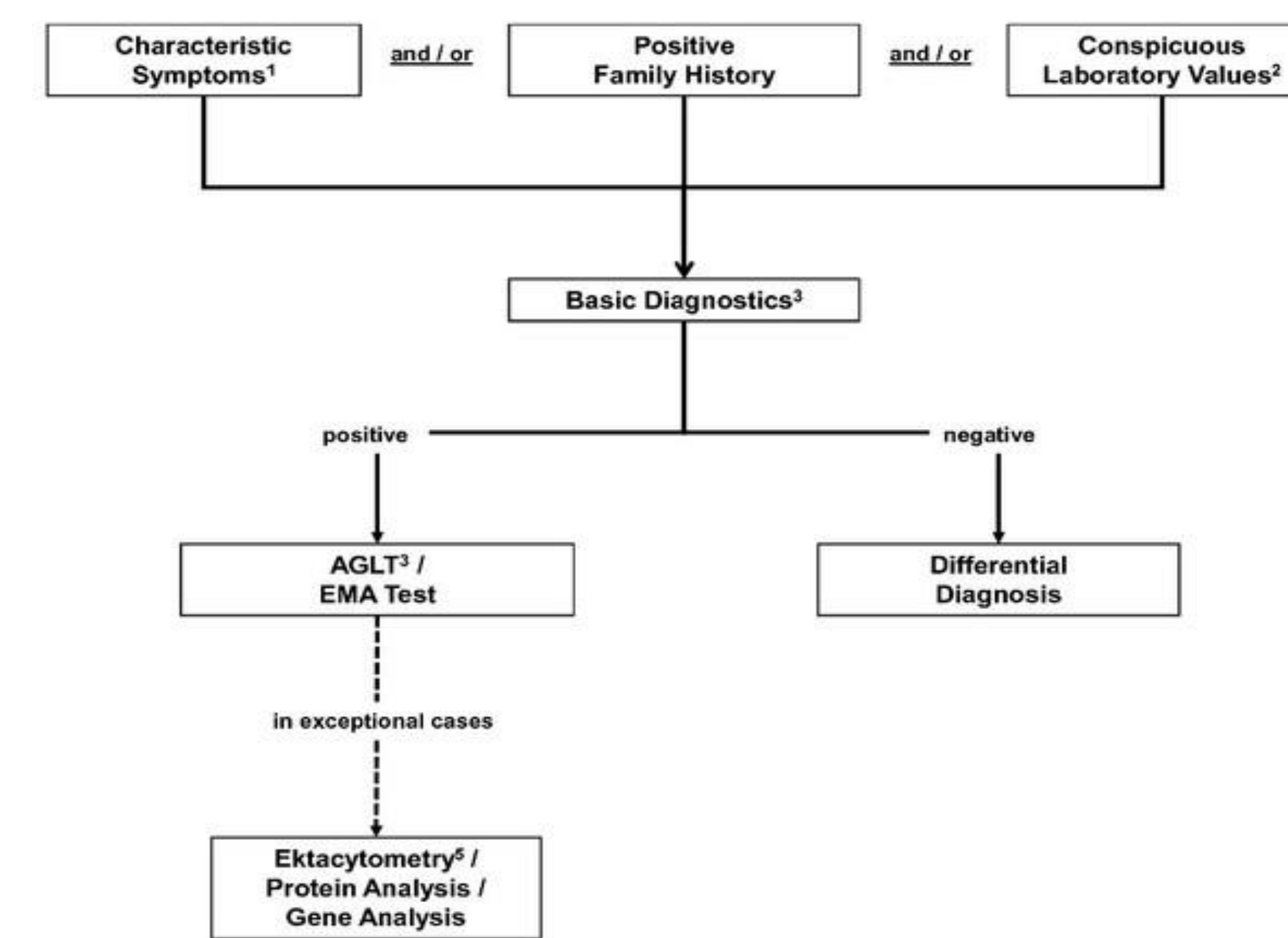

(Eber et al., 2012)

Pathophysiology

Cells in HS have distorted Na^+/K^+ fluctuations. The membrane proteins in the red blood cells are changed. The normal intracellular K^+ and Na^+ are reversed in plasma. Spectrin, a structural protein of the membrane skeleton is reduced, which leads to increased loss of the outside area of the cell and makes it spherical instead of a biconcave disc. The spleen does not recognize these new transformed cells and destroys them (King & Zanella, 2013).



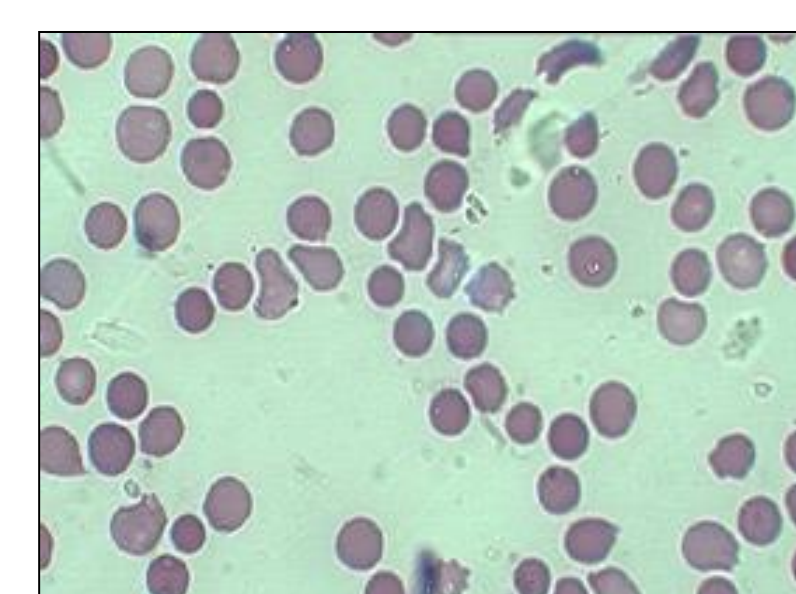

Spherocytes



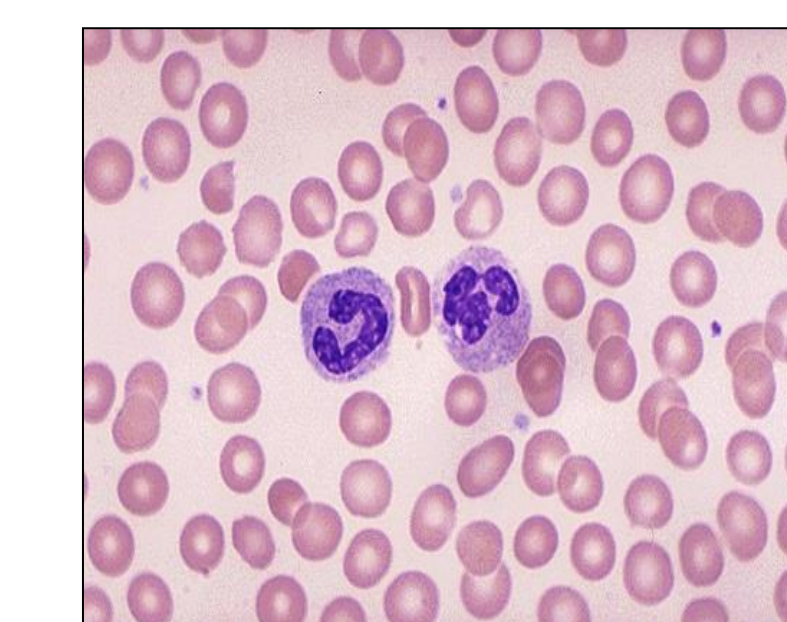

Normal RBC
(King & Zanella, 2013)

Treatments

While in hemolytic crisis: Red blood cell transfusions might be necessary (Biyiki, Gokce, Cakalagaoglu, Turkkan & Alpay, 2010)

Activity restriction is recommended, however some researchers stated that it is not necessary (Biyiki, Gokce, Cakalagaoglu, Turkkan & Alpay, 2010).

Splenectomy is the only therapy to eradicate the anemia. Hollingsworth and Rice, 2010, suggest that partial splenectomy is a better alternative since a total splenectomy would increase risk of infections and other problems. However, a re-growth of the spleen can take place, so close observation is crucial.

Antibiotic prophylactic is recommended until the patient reaches the age of 18 years old. If after surgery the anemia still continues, the HS diagnosis might be inadequate (Hollingsworth & Rice, 2010).



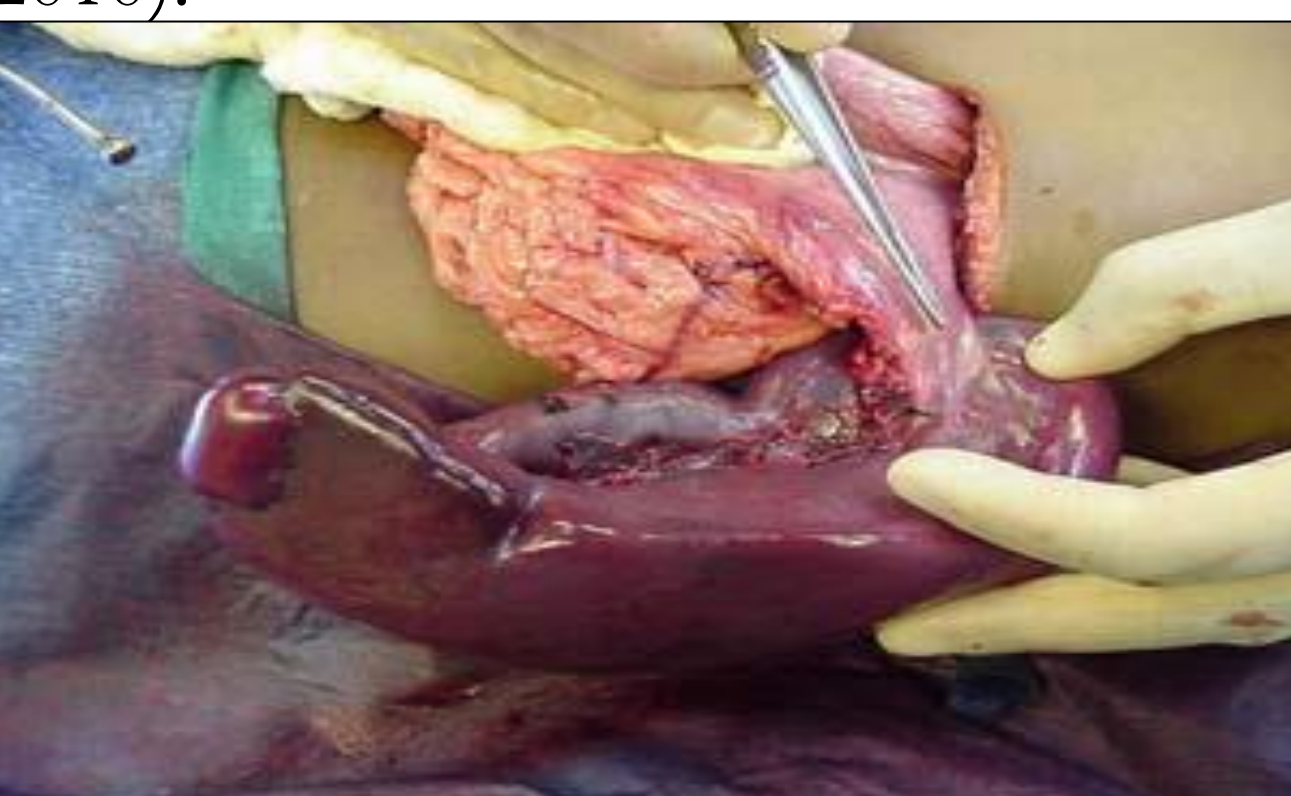

Partial splenectomy (Hollingsworth & Rice, 2010).

References

- Biyikli N., Gokce, I., Cakalagaoglu, F., Turkkan, E., & Alpay, H. (2010) Hereditary spherocytosis with immunoglobulin a nephropathy. *Iranian Journal Of Kidney Diseases*, 4(1), 78-81.
- Bharne, S., Gowler, V., Dias, M., (2012) Anesthetic management of a patient with hereditary spherocytosis for laparoscopic cholecystectomy and splenectomy. *Saudi J Anaesth*, 6(4) 438-439. PubMed. Doi:10.4103/1658-354X.105908
- Christensen, R., & Henry, E. (2010). Hereditary spherocytosis in neonates with hyperbilirubinemia. *Pediatrics*, 125(1), 120-125. doi:10.1542/peds.2009-0864
- Eber, S., Ehninger, G., Goede, J., Gassmann, W., Heimpe, H., Schrezenmeier, H., Sillaber, C., & Wormann, B. (2012) Hereditary spherocytosis (spherocytic anemia). *Onkopedia Guidelines*. Retrieved from: <https://www.onkopedia-guidelines.info/en/onkopedia/guidelines/hereditary-spherocytosis-spherocytic-anemia>
- Hollingsworth, C., & Rice, H. (2010) Hereditary spherocytosis and partial splenectomy in children: review of surgical technique and the role of imaging. *Pediatric Radiology*, 40(7), 1177-1183. doi:10.1007/s00247-009-1519-8
- Huq, S., Pietroni, M., Rahman, H., & Alam, M. (2010) Hereditary spherocytosis. *Journal Of Health, Population & Nutrition*, 28(1), 107-109.
- King, M. J., & Zanella, A. A. (2013). Hereditary red cell membrane disorders and laboratory diagnostic testing. *International Journal Of Laboratory Hematology*, 35(3), 237-243. doi: 10.1111/ijlh.12070
- MedlinePlus (Internet). Bethesda (MD): *National Library of Medicine (US)*; 2013 Hereditary Spherocytosis. Retrieved from: <http://www.nlm.nih.gov/medlineplus/heartattack.html>
- Additional Sources:**
- Gallagher, P. (2013). Abnormalities of the erythrocyte membrane. *Pediatric Clinics of North America*, 60(6), 1349-1362. doi: 10.1016/j.pcl.2013.09.001
- Hsiao, M., Shtya, C. Nathens, A., de Mestral, C., Hill, A., & Langer, J. (2013). Is Activity restriction appropriate for patients with hereditary spherocytosis? A Population-based analysis. *Annals of Hematology*, 92(4), 523-525. doi: 10.1007/s00277-012-1665-1
- Kalyan, M., Kanitkar, S., Gaikwad, A., & Kumar, H. (2014). Hereditary spherocytosis. *Medical Journal of Dr. D. Y. Patil University*, (2).
- King, M., & Zanella, A. (2013). Hereditary red cell membrane disorders and laboratory diagnosis testing. *International Journal of Laboratory Hematology*, 35(3), 2037-243. Doi:10.1111/ijlh.12070
- Muller, F., Lainey, E., Feneteau, O., Da Costa, L., Schillinger, F., Bailly, N., &... Chatelain, B. (2011). Additional erythrocytic and reticulocytic parameters helpful for diagnosis of hereditary spherocytosis: results of a multicentre study. *Annals of Hematology*, 90(7), 759-768. doi: 10.1007/s00277-010-1138-3